

## **Case Report**

# A serious pulmonary infection secondary to disseminated Strongyloidiasis in a patient with Nephrotic syndrome

Mingming Ma, Shuang Cui, Ting Luo, Zhanhua Chen, Xiangnan Dong, Sibo Huang and Lianghong Yin\*

Department of Nephrology, The First Affiliated Hospital of Jinan University, Guangzhou, China

\*Address for Correspondence: Lianghong Yin, MD, PhD, Department of Nephrology, The First Affiliated Hospital of Jinan University, Guangzhou, 510630 China, Tel: 86-020-3868-8449; Email: yin-yun@126.com

Submitted: 23 March 2019 Approved: 02 April 2019 Published: 03 April 2019

Copyright: © 2019 Ma M, et al. This is an open access article distributed under the Creative Commons Attribution License, which permits unrestricted use, distribution, and reproduction in any medium, provided the original work is properly cited

**Keywords:** Strongyloides stercoralis; Sputum; Nephrotic syndrome



### **Abstract**

We report a case involving infection with *Strongyloides stercoralis* found in the sputum of a 66-year-old male patient who had a medical history of nephrotic syndrome and was treated with methylprednisolone and monthly intravenous cyclophosphamide therapy 3 months previously. This patient presented with stubborn pulmonary symptoms and signs, which was the mechanical destruction caused by larval migration. We found *strongyloides* in his sputum that provided diagnostic proof.

#### Introduction

Worldwide, approximately 300-400 million people are infected with strongyloidiasis. This parasite is mainly prevalent in the tropics and subtropics, but also in countries with temperate climates [1]. *Strongyloides stercoralis* (*S. stercoralis*) is a facultative parasite. Adult worms live in the host's small intestine, such as humans, cats, dogs, etc. The larvae can invade the liver, brain, lung, and kidney, as well as other organs, causing strongyloidiasis. Most patients with *S. stercoralis* infection has no symptom. When the patients suffered blow conditions, they will have more chance to get infection, including use immunosuppressive medication, altered cellular immunity, Organ transplantation, hematologic malignant disease, human immunodeficiency virus, malnutrition states, diabetes mellitus, rheumatoid arthritis, and chronic alcohol consumption. In these patients, *S. stercoralis* can lead to hyper infection syndrome and disseminated disease, if not recognized and treated aggressively, which can associate with a high mortality rate. Pulmonary strongyloidiasis is one of the most important signs of disseminated strongyloidiasis in immunosuppressed patients [2].

*S. stercoralis* has 2 important stages in the life cycle, namely, rhabditiform and filariform. In the rhabditiform stage, *S. stercoralis* lays eggs that hatch into larvae in the duodenum. In the filarial stage, larvae in contaminated soil enter the human skin and then transported to the lungs, where they were carried through the bronchial tree to the pharynx, and then reach the small intestine [3]. Infective *S. stercoralis* larvae can replicate in the bowel and directly auto infect positive individuals-autoinfection allows it to survive in a human host for many years [4]. Without appropriate therapy, the infection does not resolve and may persist for life.

Steroid pius immunosuppressive agents' therapy is usually recommended for patients with nephritic syndrome. Long term effect of steroid and immunosuppressive agents can result in immune function damage, increasing risk of opportunistic infection.



# **Case Presentation**

A 66-year-old male had a 6-month history of edema. Two weeks before, he presented with cough, usually accompanied with blood-tinged sputum. He had a poor appetite, fatigue, abdominal distension and an obvious weight loss, but without fever, chills, night sweats, or chest pain, and he don't have shortness of breath. Past medical history included hypertension and gout, and he had no specific history of tuberculosis. He was well until 6 months before admission, when he was admitted to our hospital due to nephrotic range proteinuria. Laboratory data showed large amounts of proteinuria (measurement of urinary protein in random urine samples up to3+), and severe hypoalbuminemia (serum albumin,1.31g/dl). The serum creatinine level was high (1.64mg/dl) on admission. Kidney biopsy had been performed at that time. The diffusely thickened basement membrane was seen with global sclerosis in 3 out of 18 glomeruli. Amounts of subepithelial immunoglobulin-containing deposits also was seen along the glomerular basement membrane (GBM). Tubular atrophy and proportional interstitial fibrosis were seen in 15% of submitted tissue surface. Immunofluorescence (2 glomeruli studied) revealed 3+ IgG deposition, mainly along glomerular capillary. The diagnosis of idiopathic membranous nephropathy was made (Figure 1).

He was treated with methylprednisolone 40 mg daily and cyclophosphamide 1.0g monthly. However, the treatment effect was not ideal, he had no responded to a 3-month course of therapy. He was originally a resident of Guangdong Province. In his past medical history, there was no positive finding or symptoms of StrS infection, although specific examination for Strs was not performed. On admission, he had an increased C-reactive protein level of 110 (normal, <10) mg/L, a white blood cell count of 11.34 (normal, 4.0-10.0) ×109/L, a neutrophil percentage of 90.6% (normal, 50-70%), and an erythrocyte sedimentation rate of 96 (normal, <15) mm/h but had a decreased eosinophil percentage of 0.1% (normal, 0.5-5%). Coagulation-related tests and his platelet count were normal; therefore, hemoptysis caused by coagulation dysfunction was not considered. Tuberculosis and heart failure were excluded with a related examination. There was no apparent evidence of lung cancer or bronchiectasia in the X-ray test. To our surprise, the larvae of S. stercoralis were found in a routine sputum smear slide (Figure 2). The larvae were also found in his feces and gastric juice. On eighth hospital day, his general condition deteriorated rapidly, and the patient developed dyspnea. A chest X-ray scan demonstrated diffuse alveolar infiltrates (Figure 3). He was sent to the intensive care unit due to worsening dyspnea and acute respiratory failure. The treatment was started with albendazole combined with ivermectin immediately, unfortunately the patient died soon after, with progressing dyspnea, intractable hypoxemia and respiratory failure, on the fifth hospital day and only 5 days after the diagnosis of S. stercoralis. After the discussion by nephrologists and ICU physicians, to our opinion the cause of the patient's death was considered as ARDS (Acute respiratory distress syndrome, ARDS) caused by severe nematode infection

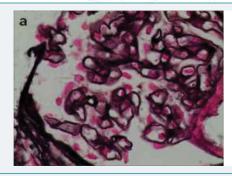

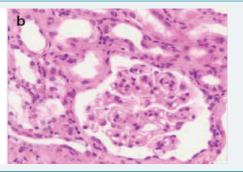

Figure 1: (a) Light microscopy showing diffusely thickened basement membrane (Jones methenamine silver, original magnification x 400). (b) Light microscopy showing unremarkable proliferation of mesangial cell endothelial cells (hematoxylin and eosin. original magnification x200).

Published: April 03, 2019 72/7



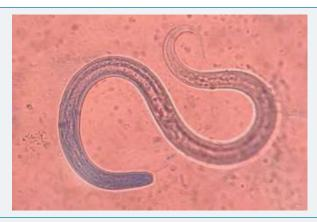

Figure 2: Sputum showing larvae of strongyloides stercoralis (×40).

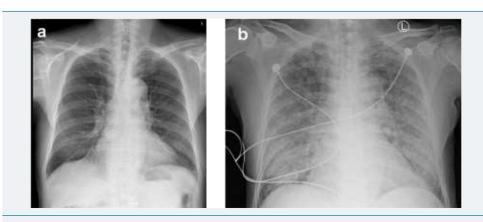

Figure 3: (a) Chest X-ray showing right lung a relatively small amount of strip-shaped and high density image. (b) 8 days later, chest X-ray showing bilateral diffuse infiltration.

and multiple organ failure. Moreover, the massive disintegrating of *S. stercoralis* after antiparasitic drugs treatment may induce fatal hypersensitivity reaction. Due to the traditional Chinese culture, the patient's family member refused to perform autopsies, so we couldn't get clarify diagnosis.

#### **Discussion**

Strongyloidiasis is an infection caused by *S. stercoralis*. It is an endemic disease in tropical and subtropical areas in the world. In China, it is also an endemic parasite in southern especially in Yunnan province. Steinmann P and colleagues in China reported a prevalence of 11.7% in southern Yunnan Province, China [5]. Because of common, good sanitary conditions, we used to ignore parasites as a source of infection.

Clinical symptoms of the infection can range from asymptomatic eosinophilia to systemic disseminated disease when immunosuppression is practiced. Diagnosis of dormantinfection is difficult due to limitations of current parasitological detection system. Defects in cell-mediated immunity and corticosteroid use are considered the major risk factors for development of Strongyloides hyperinfection in immunocompromised hosts [6]. A total of 19 cases of disseminated *S. stercoralis*-associated glomerular diseases have been reported [7]. But in china, there are few reports of Strongyloides hyperinfection syndrome. Physicians usually consider symptoms that persist after corticosteroid or immunosuppressive therapy attributable to the sensitivity of the drug. This case reminds us to consider infection with *S. stercoralis*.

The larvae of *S. stercoralis* that were found in the patient's sputum provide diagnostic proof of disseminated strongyloidiasis. Boulware et al., reported that about 84% of strongyloidiasis cases have an eosinophil percentage of >5% [8]. The other patients,

Published: April 03, 2019 73/7



especially immunocompromised patients with disseminated strongyloidiasis who have a secondary response to *S. stercoralis*, may have a normal or reduced eosinophil count, as this case did. Thus, we could not exclude a parasitic infection with a normal or reduced eosinophil count.

The mortality rate for disseminated strongyloidiasis is as high as 86% among compromised hosts [9]. Corticosteroid treatment in such cases can predispose to the development of hyperinfection syndrome possibly by steroid-induced suppression of eosinophil and lymphocyte activation. Thus, early detection of underlying *S. stercoralis* infections in such individuals is extremely important, as disseminated strongyloidiasis is potentially fatal.

Grover et al. reported a case of *S. stercoralis* infection syndrome in a patient underwent orthotopic heart transplantation. That patient had a significant increase in peripheral eosinophilic cells (up to 20%) serval months before transplantation which provide clues for the diagnosis of parasitic infection. In our case, we retrospectively checked the patient's peripheral blood before the use of hormones and immunosuppressants, but we found no significative about blood eosinophils.

The evaluation of the patients about tumor and infection before the use of glucocorticoid and immunosuppressants is necessary. However, screening for parasitic infections is not routine. In our opinion, the patients from epidemic areas or has risk factors for subclinical parasitic infection should be further evaluated for active or latent infection. In addition, patients had an increase in peripheral blood eosinophilic cells should be carefully examined for parasitic infections before taking glucocorticoid and immunosuppressants. This patient only had a 3-year history of hypertension, he was usually healthy without the habit of eating raw seafood. No abnormalities were found in the blood routine and fecal routine, and there was no evidence of parasite in his fecal before the use of glucocorticoid and immunosuppressants. Due to the limitations of test method, we couldn't identify the parasitic infections earlier. Meanwhile, we checked the infection about *S. stercoralis* in patient's family members, there were no signs of infection, suggesting that the patient's infection may due to the use of glucocorticoid and immunosuppressant.

The diagnosis of *S. stercoralis* infection is difficult, owing to the limitation of check method. The sensitivity of parasite detection in fecal routine is pretty low, and continuous detection of two or more specimens is needed to increase the detection rate. The new luciferase immunoprecipitation method has improved the sensitivity and specificity of monitoring *S. stercoralis*, but this method couldn't distinguish past or present infections, so it cannot be widely used.

In conclusion, this case reminds us of the possibility of infection with *S. stercoralis* in immunosuppressed patients. We also recommend that a normal or reduced eosinophil count does not exclude a parasitic infection. Early detection of a potential parasitic infection is important, as disseminated strongyloidiasis is potentially fatal.

# **Acknowledgements**

This work was supported by grants from the Science and Technology planning Project of Guangzhou City, China, with grant number: 201604020175.

#### **Author contributions statement**

Mingming Ma wrote the manuscript. Shuang Cui, Ting Luo edited the manuscript. Zhanhua Chen, Xiangnan Dong, Sibo Huang provided pathological pictures. Lianghong Yin is the guarantor of this work and take responsibility for the integrity of the data. All authors declared no conflict of interest.

Published: April 03, 2019 74/7



# References

- Olmos JM, Gracia S, Villoria F, Salesa R, González-Macías J. Disseminated strongyloidiasis in a patient with acquired immunodeficiency syndrome. Eur J Intern Med. 1996; 132: 977-978. Ref.: http://tinyurl.com/y4knykpk
- 2. Guo J, Sun Y, Man Y, Huang X, Qin Q, et al. Coinfection of Strongyloides stercoralis and Aspergillus found in bronchoalveolar lavage fluid from a patient with stubborn pulmonary symptoms. J Thorac Dis. 2015; 7: E43-46. Ref.: http://tinyurl.com/y5cejm63
- 3. World Health Organization. Soil-transmitted helminth infections [Internet]. Geneva: World Health Organization. 2017; Ref.: http://tinyurl.com/lttp57c
- 4. Tanton DD, Duming S, Chambers S. Pulmonary hyperinfection with Strongyloides stercoralis in an immunocompetent patient. Journal of General Internal Medicine. 2002; 17: 72-73. Ref.: http://tinyurl.com/y6xvcesm
- Steinmann P, Zhou XN, Du ZW, Jiang JY, Wang LB, et al. Occurrence of Strongyloides stercoralis in Yunnan Province, China, and comparison of diagnostic methods. Plos Negl Trop Dis. 2007; 1: e75. Ref.: http://tinyurl.com/y3sxpl9r
- Rogers JW Jr, Nelson B. Strongyloidiasis and malignant lymphoma. "Opportunistic infection" by a nematode. JAMA. 1966; 195: 685-687. Ref.: http://tinyurl.com/y4keso4j
- Merzkani M, Uppal NN, Ross DW, Goyal PG, Malhotra P, et al. Strongyloides Stercolaris-Associated Tip Variant Focal Segmental Glomerulosclerosis. Kidney Int Rep. 2018; 3: 14-18. Ref.: http://tinyurl.com/yy34nxjv
- Boulware DR, Stauffer WM, Hendel-Paterson BR, Rocha JL, Seet RC, et al. Maltreatment of Strongyloides infection: Case series and worldwide physicians-in-training survey. Am J Med. 2007; 120: 545.e1–8. Ref.: http://tinyurl.com/y6q5frv3
- 9. Namisato S, Motomura K, Haranaga S, Hirata T, Toyama M, et al. Pulmonary strongyloidiasis in a patient receiving prednisolone therapy. Intern Med. 2004; 43: 731-736. Ref.: http://tinyurl.com/y4fdv8oz

Published: April 03, 2019 75/75

